Organizzazione del tessuto muscolare striato cardiaco

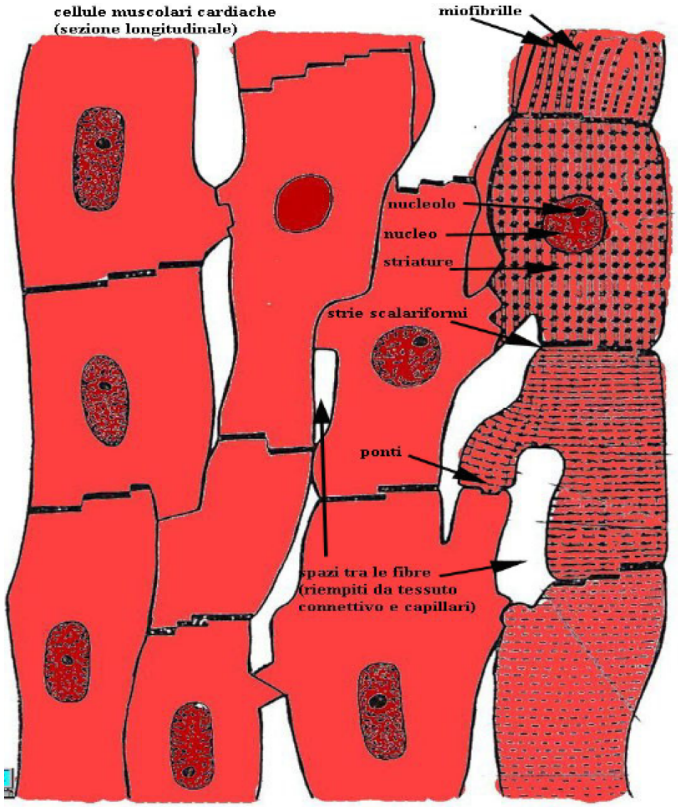

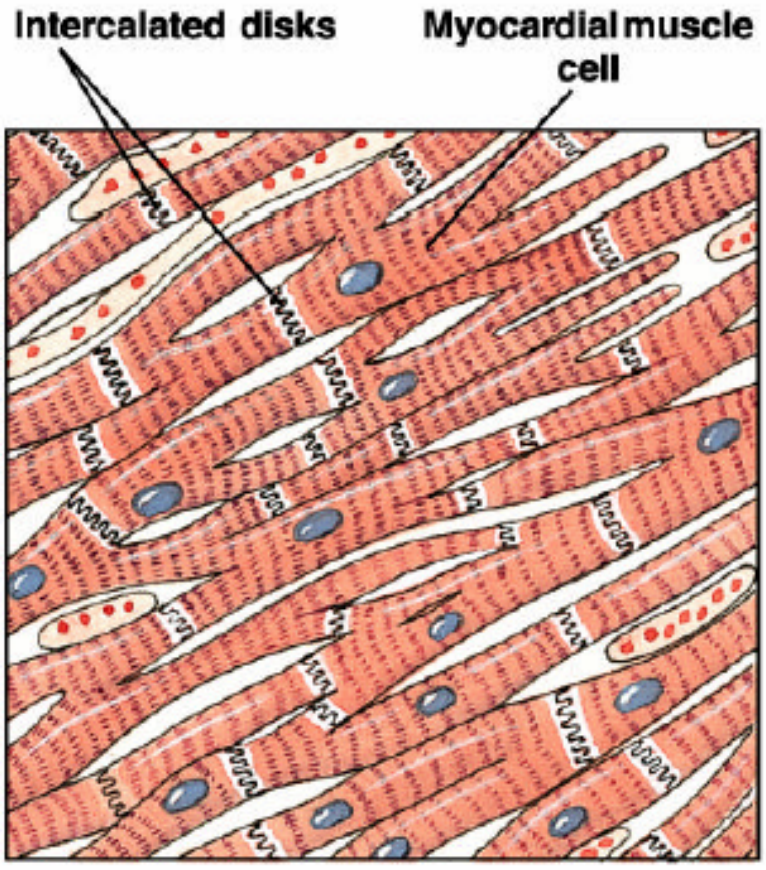

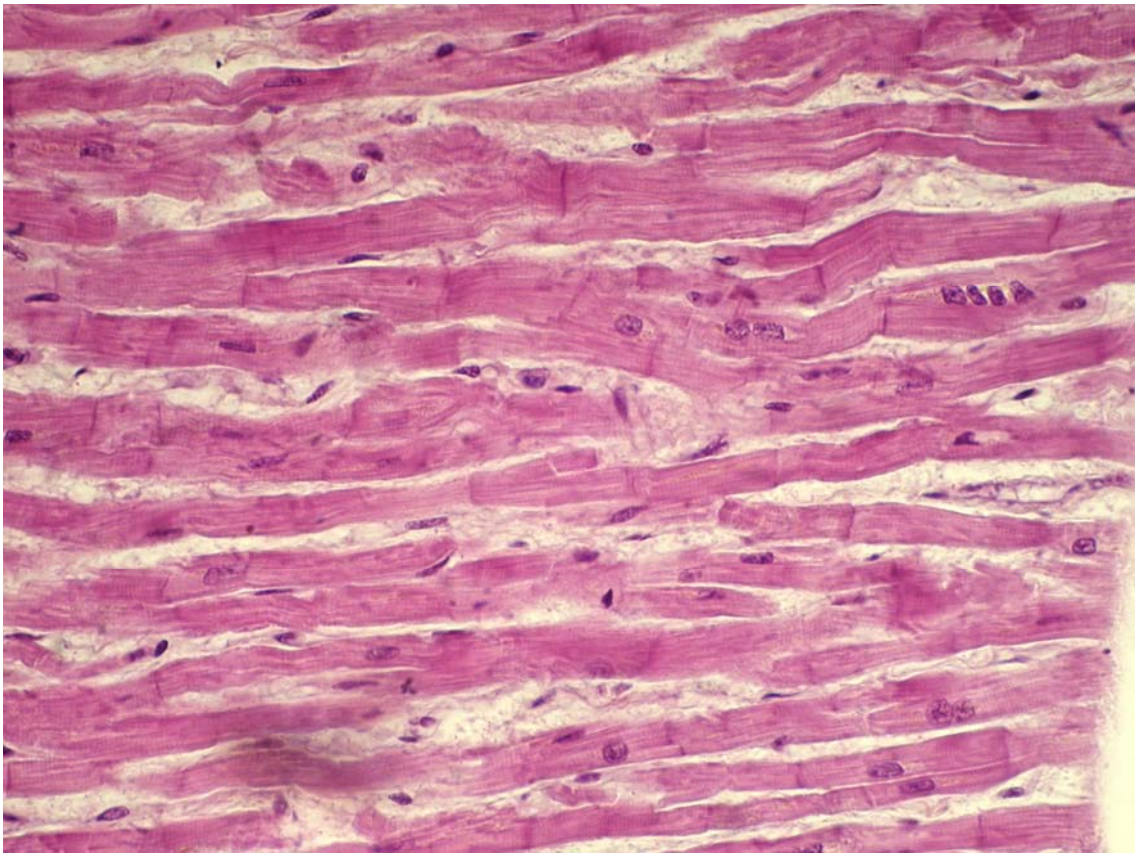

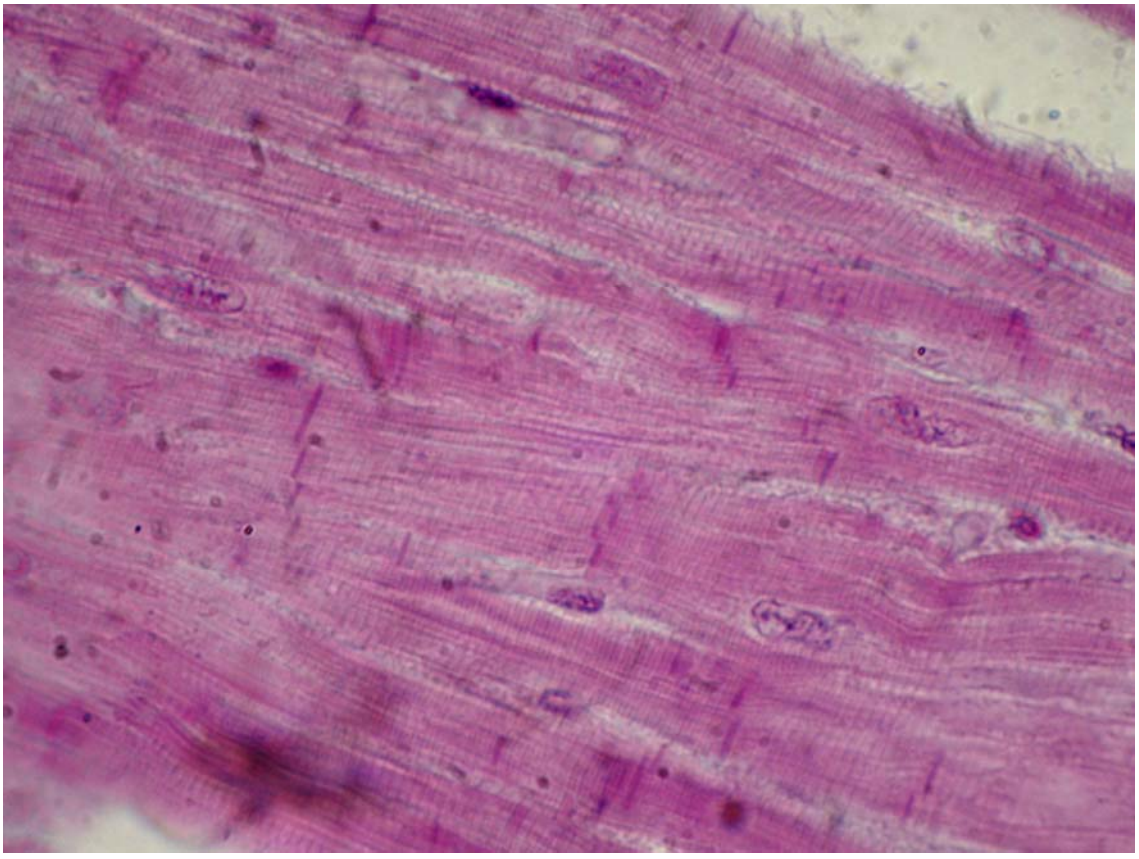

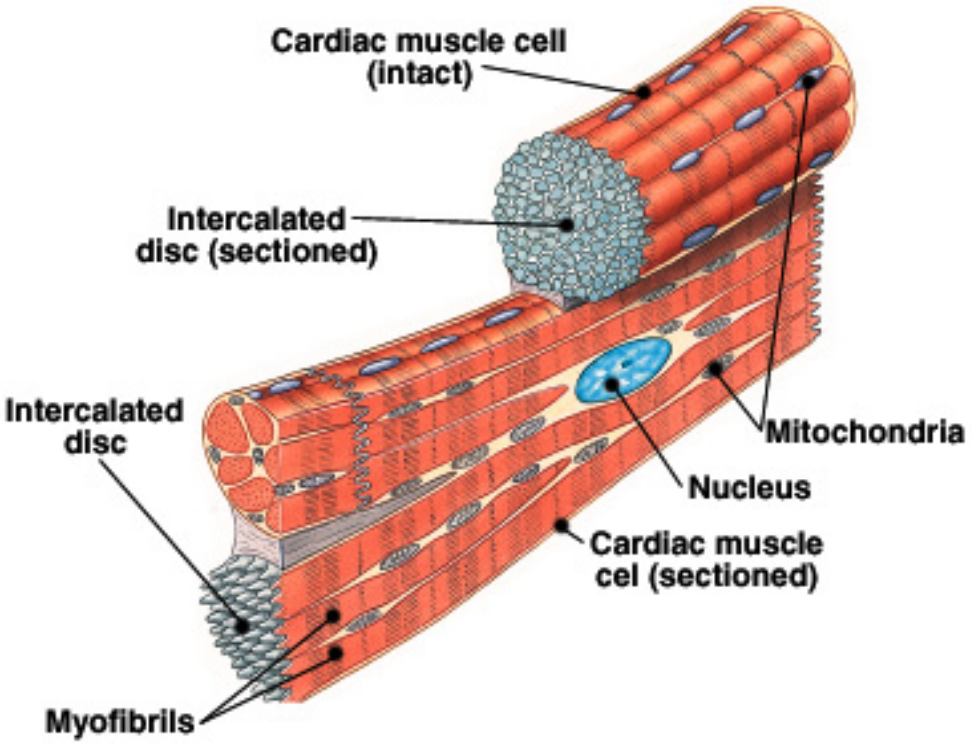

Cardiomiocita al M.E.

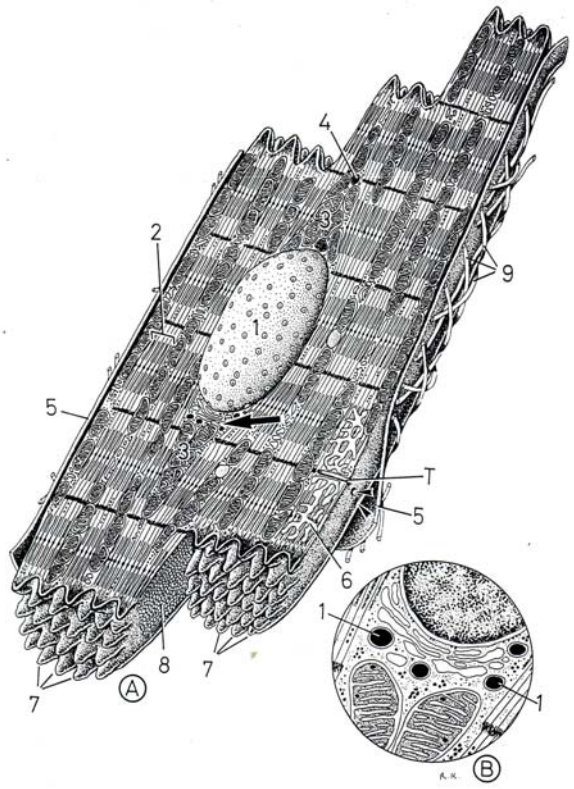

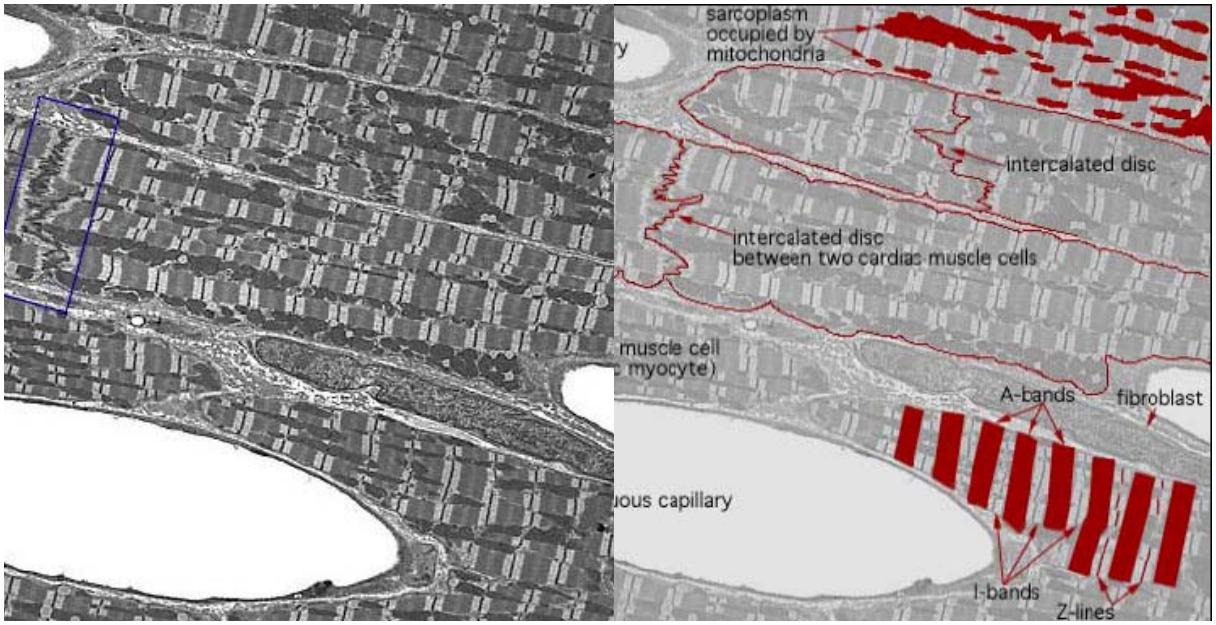

Cardiomiocita: reticolo sarcoplasmatico e tubuli T

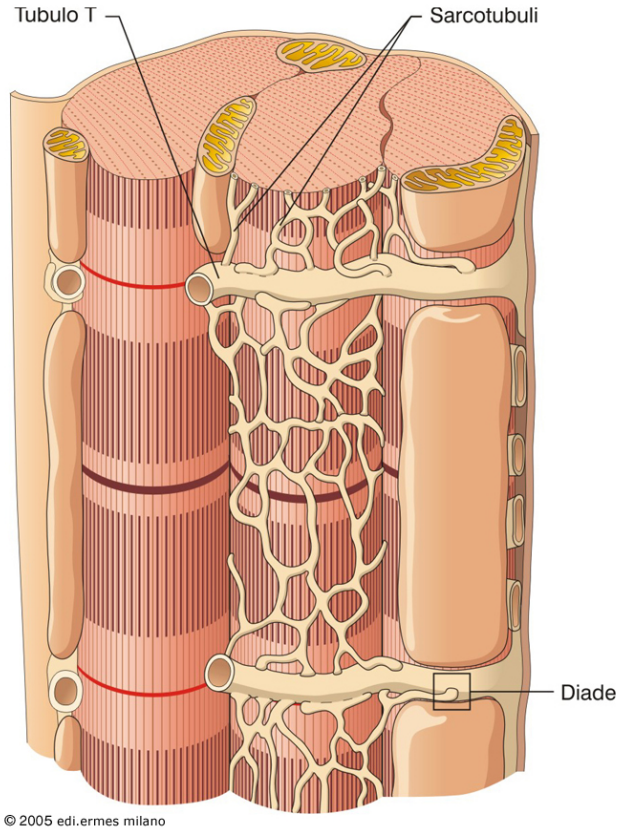

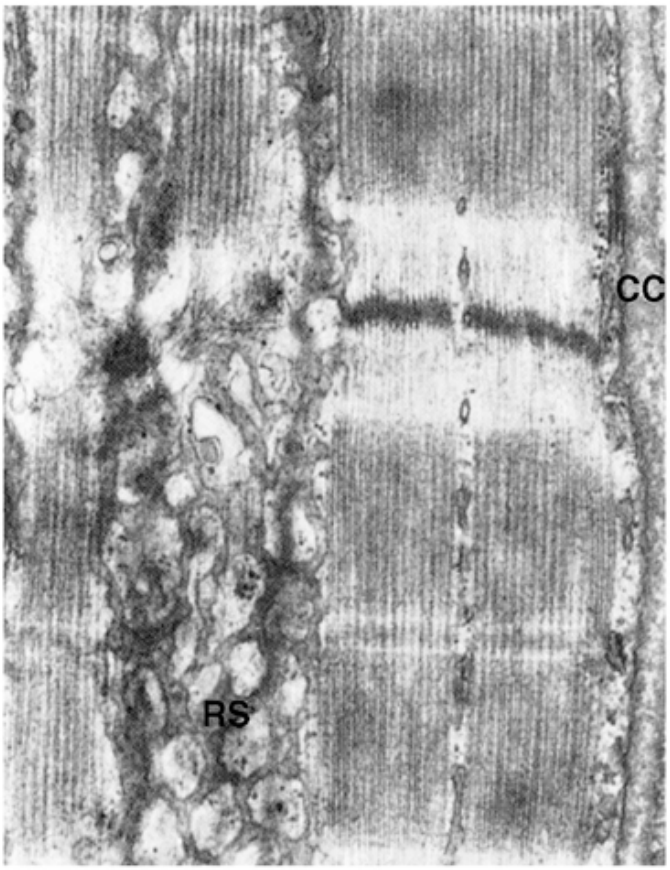

OOBA © 2006 edi.ermes milano

Dischi intercalari

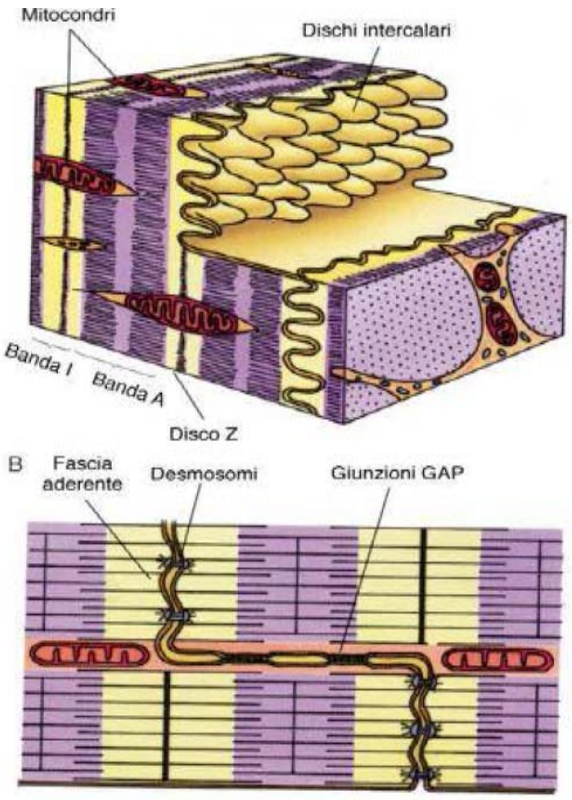

Principali componenti delle strie intercalari

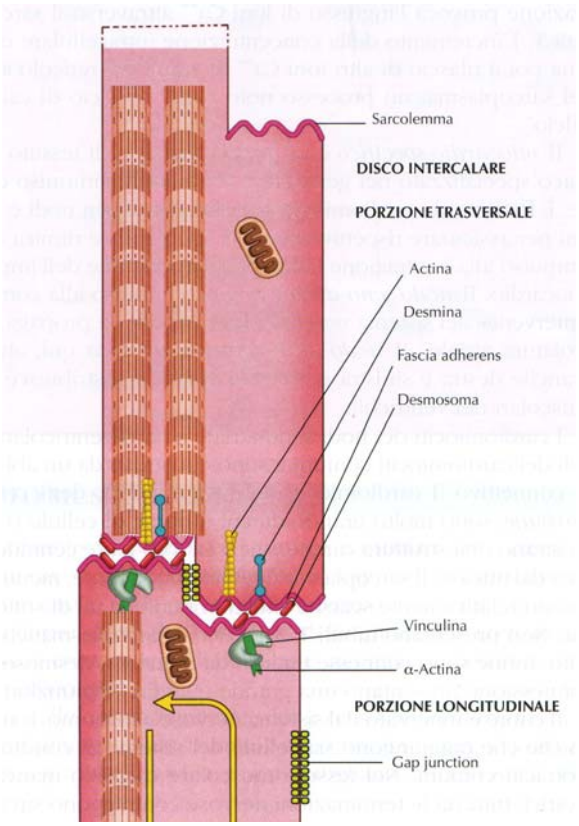

Dischi intercalari

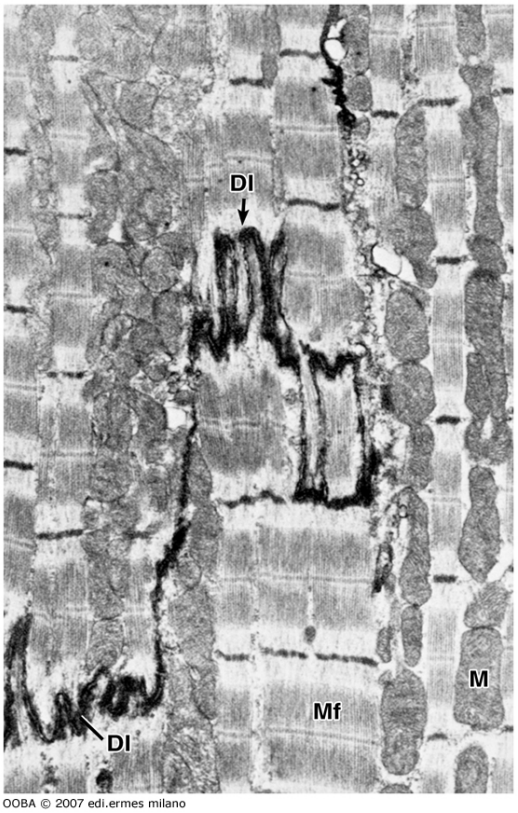

OOBA © 2007 edi.ermes milano

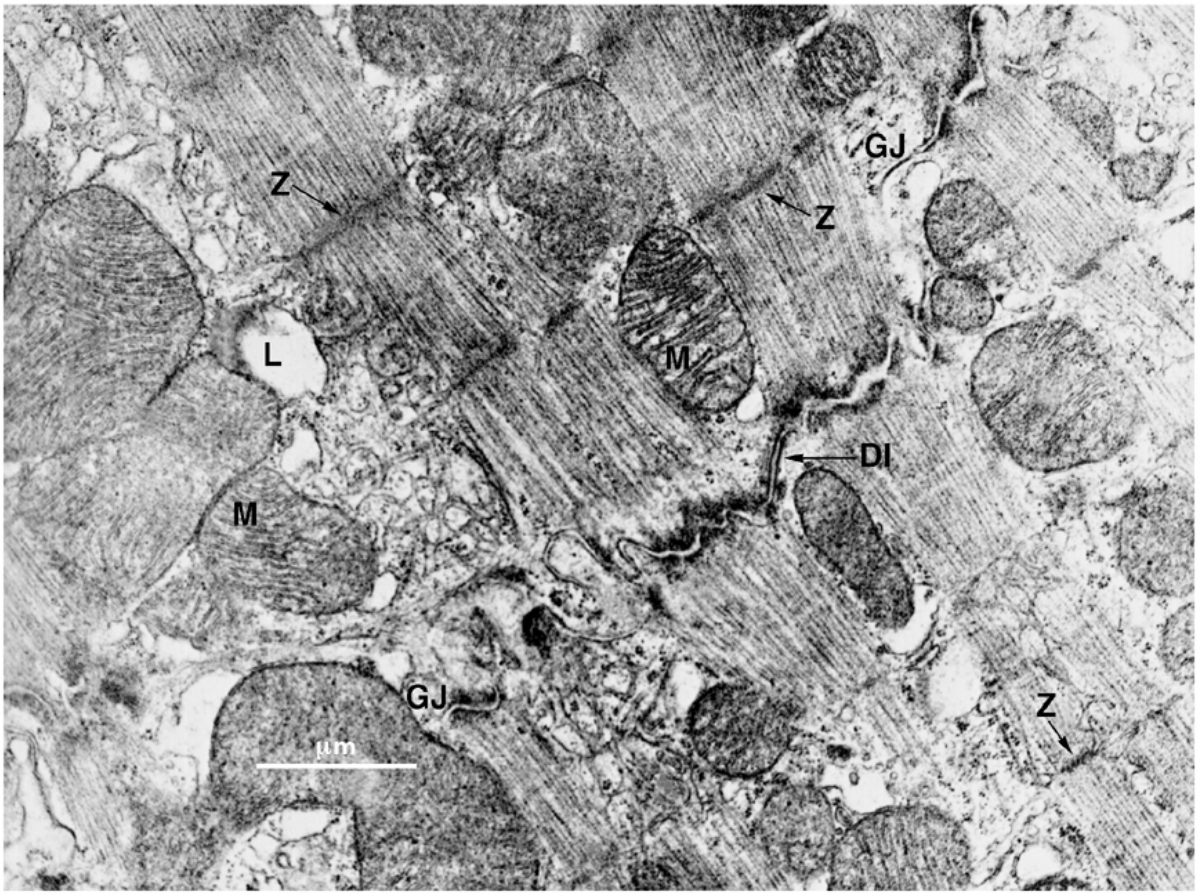

OOBA © 2007 edi.ermes milano

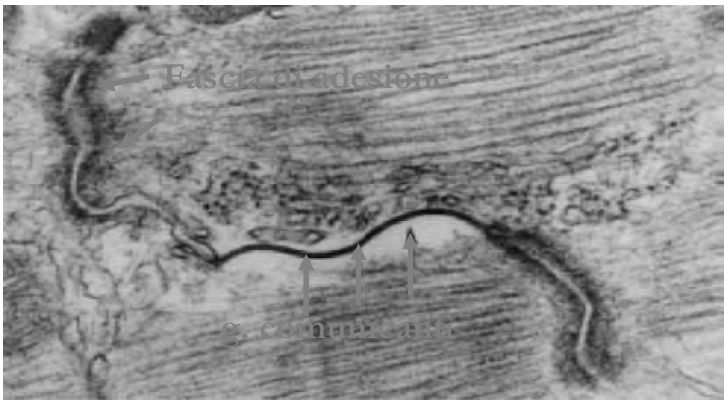

Sistema di conduzione

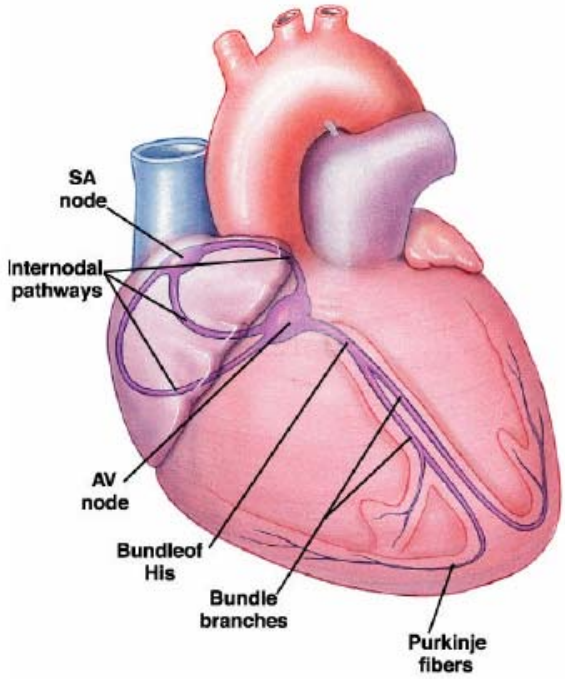

Il tessuto nodale è localizzato a livello del nodo seno-atriale e del nodo atrio-ventricolare, entrambi dotati di autoeccitabilità.

Il tessuto di conduzione è rappresentato dai fasci internodali, a livello atriale e dal Fascio di His-fibre del Purkinje, a livello ventricolare.